



**KCON**  
Birthing Center

Patient Name: Marla Trent  
 Patient No.: 320002  
 LMP: 19 wks ago  
 GA by LMP: 19w 4d  
 GA by First Study:  
 GA by Today's US: 20w 1d  
 History/Indications Anatomy

Study Date:  
 Referring MD: Carol List, CNM  
 Sonographer: Leslie Miller, RDMS  
 DOB, Age: 28  
 Pregnancies:  
 GA Selected: 20w1d (Sonographic)  
 EDD: 19w6d from now

**CLINICAL SUMMARY**

Type of Gestation: Singleton  
 Intrauterine pregnancy in vertex presentation.  
 Fetal size is appropriate for gestational age by weight.

**Fetal growth:**

Consistent with normal fetal growth

**Fetal motion and organs seen:**

A fetal bladder was observed  
 A fetal stomach was observed  
 A four chamber cardiac view was observed

**Fetal abnormalities observed:**

Fetal gender: Female  
 Placental location: Anterior.  
 Placental maturity was Grade II.  
 There is no evidence of placenta previa.  
 Amniotic fluid volume is normal.  
 The nuchal translucency was greater than 2.5 mm.  
 There was not funnelling of the internal os.  
 Uterus and adnexae: No abnormalities seen



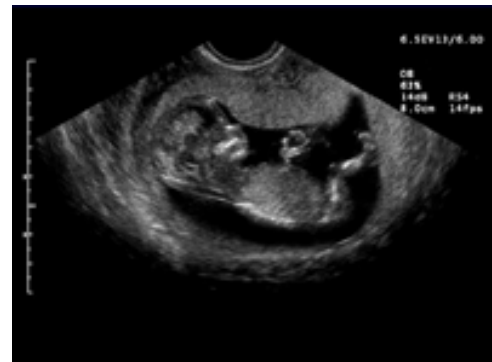

ANATOMY	Yes	No	Prev	ANATOMY	Yes	No	Prev
Regular Cardiac Rhythm	(X)	( )	( )	Thalamus	( )	(X)	( )
Body and Limb Movements	(X)	( )	( )	Nuchal Region	(X)	( )	( )
Breathing Movements	(X)	( )	( )	Cardiac Outflow Tracts:			
Lateral Ventricles	(X)	( )	( )	RVOT	(X)	( )	( )
Posterior Fossa	(X)	( )	( )	LVOT	(X)	( )	( )
Four Chamber Heart	(X)	( )	( )	Stomach on Left	(X)	( )	( )

Scan Quality: ( ) Good            (X) Satisfactory            Limited by: \_\_\_\_\_